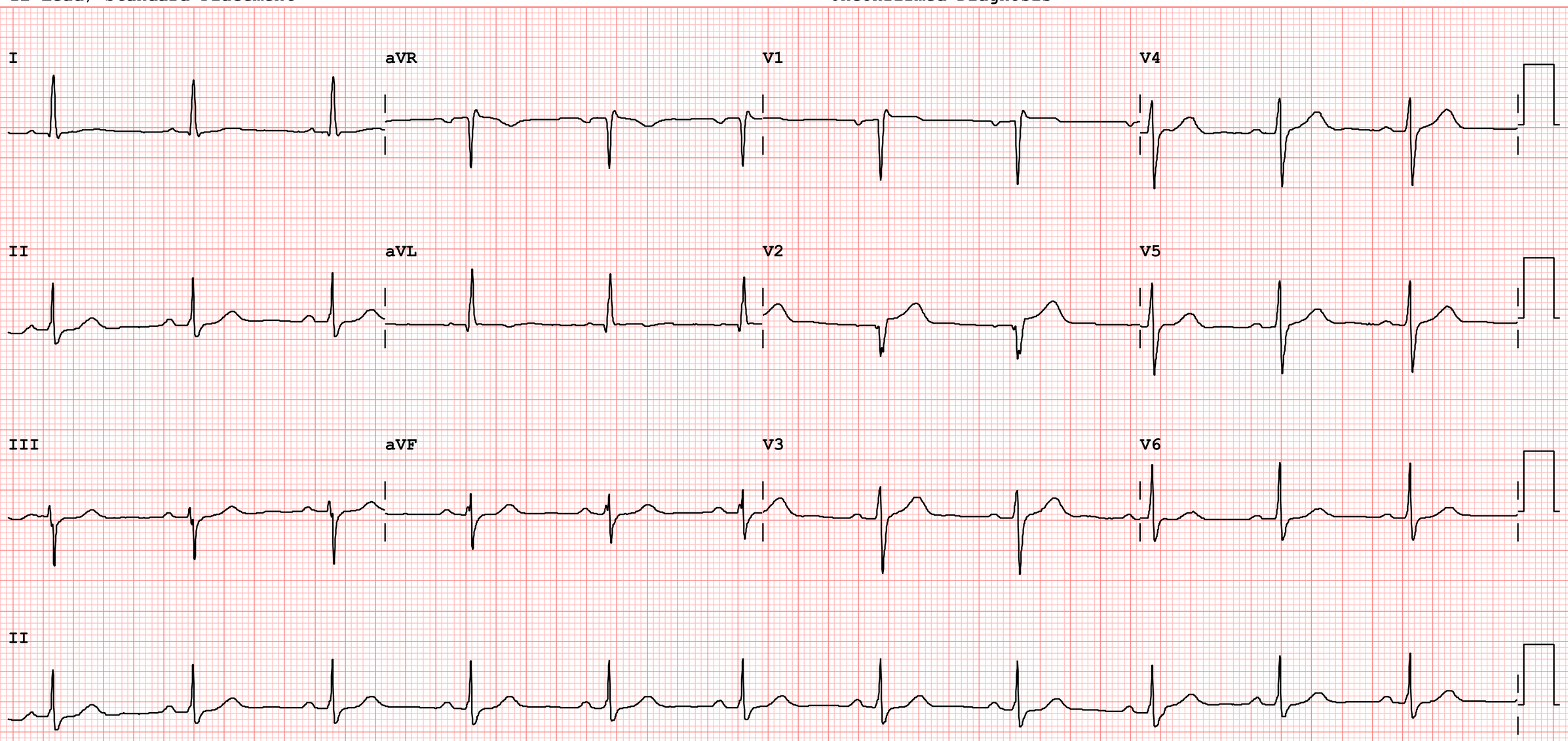
SARVADEVABATLA RAMANNA 11/01/2024 12:46:53

68 Years Male SRINIVASA HEART CENTRE,HNK,WGL.

Rate	67	. SINUS RHYTHM.....normal P axis, V-rate 50- 99	
RR	896	. PROBABLE ANTEROSEPTAL INFARCT, OLD.....Q >30mS & abn ST-T, V1-V2	
PR	168		
QRSD	104		
QT	392		
QTcB	414		
QTcF	407		
--AXIS--			
P	30		
QRS	-14	- ABNORMAL ECG -	
T	60		

12 Lead; Standard Placement Unconfirmed Diagnosis



Device: Speed: 25 mm/sec Limb: 10 mm/mV Chest: 10.0 mm/mV F 60~ 0.15-150 Hz 100B CL P?